

■ CASE REPORT

# Cerebellar Schistosomiasis: A Case Report with Clinical Analysis

Heng Wan<sup>1,\*</sup>, Ding Lei<sup>2</sup> and Qing Mao<sup>3</sup>

<sup>1</sup>Department of Neurology and Functional Neurosurgery, West China Fourth Hospital of Sichuan University, Chengdu 610041, P. R. China;

<sup>2</sup>Department of Neurosurgery, West China Hospital of Sichuan University, Chengdu 610041, P. R. China; <sup>3</sup>Department of Neurology, Huashan Hospital of Fudan University, Shanghai 200040, P. R. China

**Abstract:** The authors report here a rare case of cerebellar schistosomiasis identified by pathological diagnosis, lacking extracranial involvement. The clinical symptoms included headache, dizziness, and nausea. Studies in blood were normal and no parasite eggs were detected in stool. Computed tomography of brains showed hypodense signal, and magnetic resonance imaging showed isointense signal on T1-weighted images, hyperintense signal on T2-weighted images, and intensely enhancing nodules in the right cerebellum after intravenous administration of gadolinium. A high-grade glioma was suspected, and an operation was performed. The pathologic examination of the biopsy specimen revealed schistosomal granulomas scattered within the parenchyma of the cerebellum. The definitive diagnosis was cerebellar schistosomiasis japonica. A standard use of praziquantel and corticosteroid drugs was applied, and the prognosis was good. When the pattern of imaging examinations is present as mentioned above, a diagnosis of brain schistosomiasis should be considered.

**Key words:** *Schistosoma japonicum*, schistosomiasis, brain, computed tomography, magnetic resonance imaging

## INTRODUCTION

Schistosomiasis is one of the most widespread parasitic infections in the world. Schistosomiasis is transmitted to humans by skin contact with infected water. Three major schistosome species known to infect humans are *Schistosoma haematobium* (endemic in Africa and the eastern Mediterranean), *Schistosoma mansoni* (endemic in Africa, the Middle East, the Caribbean, and South America), and *Schistosoma japonicum* (endemic mainly in China, Japan, and the Philippines). It is estimated that more than 1,000,000 people in China are presently infected with *S. japonicum* [1,2]. Although gastrointestinal system involvement with *S. japonicum* appears to be common, brain schistosomiasis is rare. In addition, almost all brain schistosomiasis japonica are accompanied with hepatosplenomegaly.

The authors describe here a case of cerebellar schistosomiasis japonica, predominantly involving the cerebellum, identified by pathological diagnosis, without any evidence of extracranial involvement detected by routine blood, cerebrospinal fluid (CSF), and stool examinations, chest radiograph, and abdominal sonog-

raphy. This kind of clinical case is possible to occur but has not been reported in the literature with recent retrieval. The patient came from Ganzi region, Sichuan province, one of the severe endemic areas of schistosomiasis in China [3].

## CASE RECORD

A 64-year-old, right-handed, herdsman was admitted to a hospital with mild headache, dizziness, and nausea for a few weeks. No fever, convulsion, or any other symptoms were accompanied. The herdsman came from Ganzi region in Sichuan province, an endemic area of *S. japonicum* in China. His medical history was unremarkable. During the previous few weeks he had experienced intermittent episodes of headache and nausea. On admission he was found to have slow mental functions, but no major neurologic dysfunction was detected. Laboratory findings revealed a leukocyte count of 13,000/ml, a normal RBC count, and no eosinophilia. The CSF revealed normal levels of protein, glucose, and chloride. Other studies in blood and CSF were normal. No parasite eggs were detected in stool. The results of chest radiography and abdominal ultrasonography were normal. Computed tomography (CT) of the brain showed edema areas in the right cerebellum (Fig. 1A). Brain magnetic resonance (MR) imaging was performed later and revealed isointense signals on T1-weight-

• Received 22 October, 2008, revised 21 November 2008, accepted 14 January 2009.

\* Corresponding author (zeonguton@yahoo.cn)

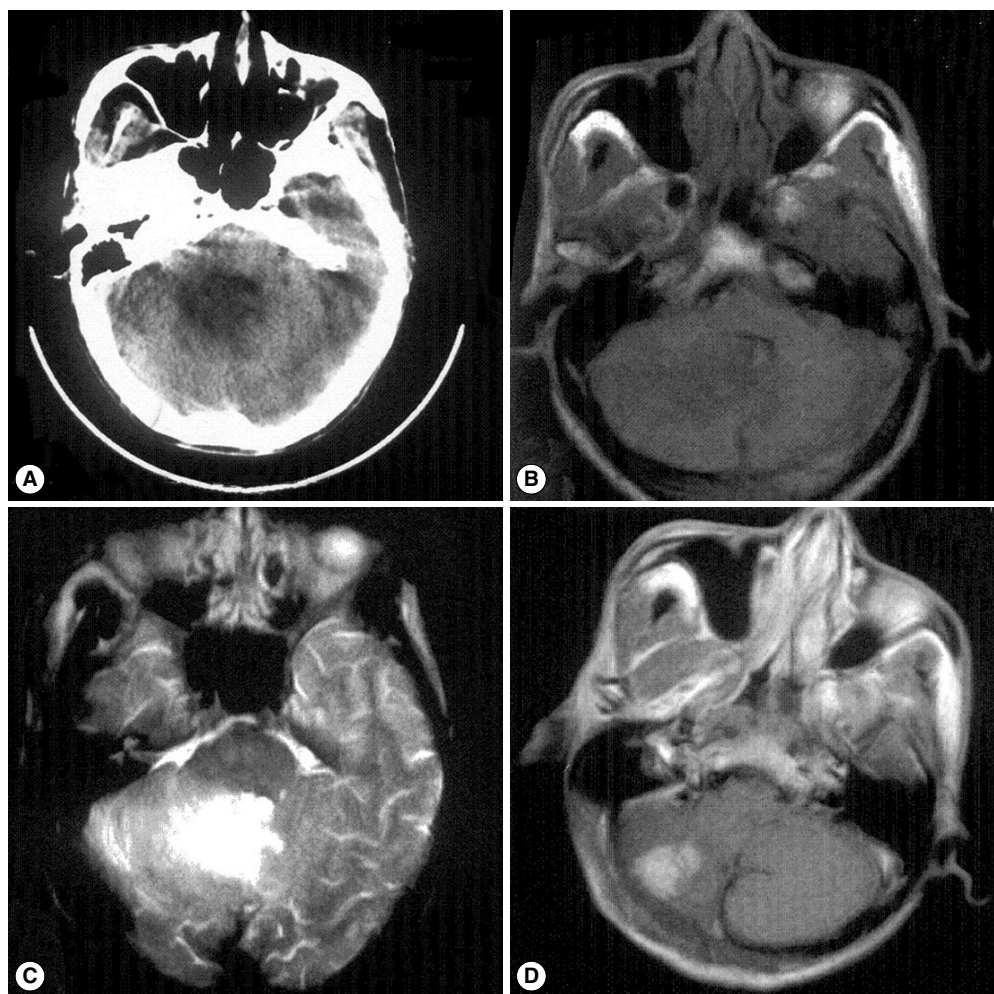

**Fig. 1.** Imaging examinations of the cerebellum. (A) Noncontrast axial CT of the brain showing edema areas in the right cerebellum, (B) Axial T1-weighted MRI of the brain showing isointense signal in the right cerebellum, (C) Axial T2-weighted MRI of the brain showing hyperintense signal in the right cerebellum, (D) Axial T1-weighted MRI after gadolinium injection showing intensely enhancing nodules in the right cerebellum.

ed images (Fig. 1B), hyperintense signals on T2-weighted images (Fig. 1C), and intensely enhancing nodules in the right cerebellum after intravenous administration of gadolinium (Fig. 1D).

The herdsman was treated with antibiotics for 14 days as the tentative diagnosis of atypical brain abscess, but still complained of dizziness and aggravating headache. Then a high-grade glioma was suspected, and an operation of total resection was performed to solve the mass effect and intracranial hypertension. However, the examination of a frozen section of the biopsy tissue specimen suggested *S. japonicum* ova and granulomas (Fig. 2). Pathologic examination of the biopsy specimen revealed sclerosing schistosomal granulomas scattered within the parenchyma of the cerebellum. The diagnosis was confirmed, and the patient was treated with praziquantel at the dose of 20 mg/kg

per day for 6 days, with concurrent administration of dexamethasone. The patient was discharged after 24 days and he was followed up 3 months later with complete resolution of the symptoms. However, the patient was lost to follow-up after a period of 6 months.

## DISCUSSION

Archeological studies have revealed that *S. japonicum* has a very long history in China. Schistosome eggs were identified in a female corpse dating back to the Western Han Dynasty some 2,100 years ago that was exhumed in 1971 in Hunan province. Schistosome eggs were also found in the liver of another corpse buried 100 years earlier in Jianglin Hsien, Hubei province. In

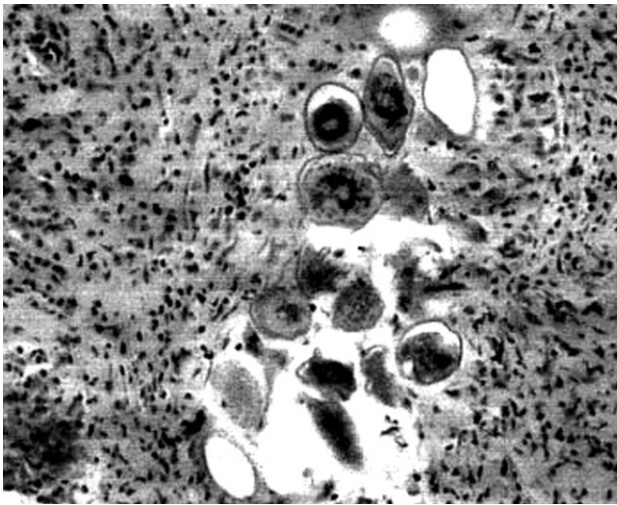

Fig. 2. Granuloma and schistosome eggs in the cerebellum of the present patient. H-E stain,  $\times 100$ .

old volumes of traditional Chinese medicine, a description of clinical symptoms resembling Katayama fever (acute schistosomiasis) can be traced back to 400 B.C. [3].

As mentioned above, 3 major schistosome species are known to infect humans. *S. haematobium* affects urinary tract predominantly, whereas *S. mansoni* and *S. japonicum* characteristically cause intestinal and hepatosplenic diseases. Central nervous system involvement is a rare ectopic manifestation of schistosomiasis. It has been explained that the schistosome eggs are small and could reach the brain easily. The brain disease is caused by the host reaction to schistosome eggs. Some persons with eggs in the central nervous system develop no symptoms. The mechanism of egg deposition is unknown, but their presence suggests that eggs may cross the blood-brain barrier or that some worm pairs may reach the venous side of the brain circulation [4].

The clinical manifestations of brain schistosomiasis are varied. Headache, papilledema, visual abnormalities, and seizure are common manifestations in cerebral schistosomiasis, while nausea, vomiting, brain hernia, and ataxia are more common in cerebellum and brainstem schistosomiasis. As the cerebellum is rather smaller than the cerebrum, emergency operations of total resection or partial resection should be introduced to control critical intracranial hypertension and potential hernia in the cerebellum, while drug intervention and dehydration treatment are usually adequate for cerebral lesions. Duration of the symptoms varies from a few weeks to more than 1 year [5]. The presentation in pediatric patients is very similar to that observed in adults [6]. Some studies suggested that seizure is common in the chronic

stage, whereas there is increased intracranial pressure in the acute stage [7].

The diagnosis for brain schistosomiasis is difficult, as clinical findings are non-specific and laboratory changes such as eosinophilia and evidence of schistosome ova in stool or urine may or may not be present. Neuroimaging examinations can give significant help. The leptomeninges and cerebral cortex are the most common sites involved, whereas the cerebellum, thalamus, hippocampus, midbrain, basal ganglia, choroid plexus, and white matter are less frequently involved. In the mass form of brain schistosomiasis, CT typically reveals a nodular, enhancing, space-occupying lesion with surrounding edema, and contrast-enhanced T1-weighted MR images in many patients revealed a central linear enhancement surrounded by multiple enhancing punctate nodules, forming an "arborized" appearance. Pathologically, this enhancement pattern correlated with a host granulomatous response to schistosome eggs. Although the pattern is not present in all cases of brain schistosomiasis, when it is observed, a diagnosis of brain schistosomiasis should be considered [8].

Epidemiologic history in combination with positive results of cerebrospinal fluid ELISA and the patient's recovery after chemotherapy can establish the diagnosis, although biopsy of the intracerebral lesions may be considered [9,10]. However, the history of exposure to schistosome infected water is important for the diagnosis. The prognosis of schistosomiasis depends on early diagnosis and good treatment.

## REFERENCES

1. Mao SP, Shao BR. Schistosomiasis control in the People's Republic of China. *Am J Trop Med Hyg* 1982; 31: 92-99.
2. Zhou D, Li YS, and Yang X. Schistosomiasis control in China. *World Health Forum* 1994; 15: 387-389.
3. Ross AG, Sleight AC, Li Y, Davis GM, Williams GM, Jiang Z, Feng Z, McManus DP. Schistosomiasis in the People's Republic of China: prospects and challenges for the 21st century. *Clin Microbiol Rev* 2001; 14: 270-295.
4. Lee YK, Choi TY, Jin SY, Lee DW. Imported CNS schistosomiasis—a case report. *J Korean Med Sci* 1995; 10: 57-61.
5. Schils J, Hermanus N, Flament-Durant J, Van Gansbeke D, Baleriaux D. Cerebral schistosomiasis. *AJNR Am J Neuroradiol* 1985; 6: 840-841.
6. Nascimento-Carvalho CM, Moreno-Carvalho OA. Clinical and cerebrospinal fluid findings in patients less than 20 years old with a presumptive diagnosis of neuroschistosomiasis. *J Trop Pediatr* 2004; 50: 98-100.
7. Lambertucci JR. Acute schistosomiasis: clinical, diagnostic and therapeutic features. *Rev Inst Med Trop Sao Paulo* 1993; 35: 399-

- 404.
8. Ching HT, Clark AE, Hendrix VJ, Kobrine AI, Schwartz AM. MR imaging appearance of intracerebral schistosomiasis. *AJR Am J Roentgenol* 1994; 162: 693-694.
9. Richards FJr, Sullivan J, Ruiz-Tiben E, Eberhard M, Bishop H. Effect of praziquantel on the eggs of *Schistosoma mansoni* with a note on the implications for managing central nervous system schistosomiasis. *Ann Trop Med Parasitol* 1989; 83: 465-472.
10. Watt G, Adapon B, Long GW, Fernando MT, Ranoa CP, Cross JH. Praziquantel in treatment of cerebral schistosomiasis. *Lancet* 1986; 2: 529-532.